

Patient Name	MR. MANOJ RAJAIN	Client Name	EHL Healthcare Pvt. Ltd	Specimen Received	05/10/2016
Age/Sex	40/M	Client Code	MOLQ1456CM	Specimen Type	Tissue
Patient ID	011610050239	Ref. Doctor		Collection Date	05/10/2016
Specimen ID	MOLQ/B-667/16			Report Date	12/10/2016

SURGICAL PATHOLOGY REPORT

Hemorrhoids.

DIAGNOSIS

HEMORRHOIDS.

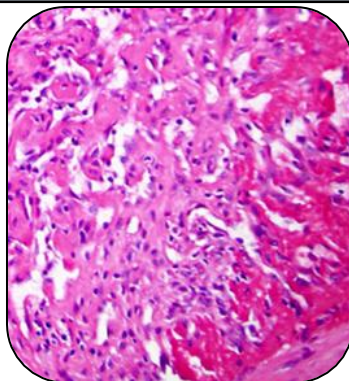

SPECIMEN

Hemorrhoids

GROSS

i) Received multiple greyish white tissue piece with 3x2 cm skin .

Microscopy

- i) Section examined shows large number of blood vessels with squamous lining epithelium.
- ii) No granuloma and no malignant cells seen.

Note : All biopsy specimen will be stored for 15 (fifteen)days, block and slides for 5(five) years only from the time of receipt at the laboratory. No request ,for any of the above ,will be entertained after the due date.

Reference

- i) Rosai and Ackerman's Surgical Pathology.
- ii) Modern Surgical Pathology.

Gulshan Yadav, MD
Consultant Pathologist