

Patient Name	MRS. URMILA SHARMA	Client Name	Lall Nursing Home & Maternity Centre	Specimen Received	26/01/2016
Age/Sex	46/F	Client Code	MOLQ1280A	Specimen Type	Tissue
Patient ID	011601260035	Ref. Doctor	Self	Collection Date	26/01/2016
Specimen ID	MOLQ/B-37/16			Report Date	30/01/2016

SURGICAL PATHOLOGY REPORT

Cystic hyperplasia without atypia, Endometrium.

DIAGNOSIS

CYSTIC HYPERPLASIA WITHOUT ATYPIA.

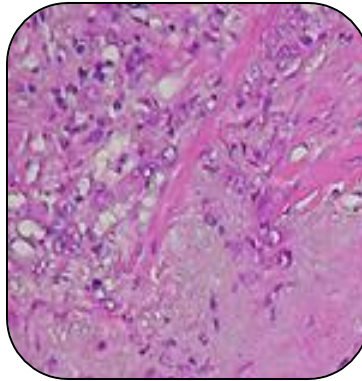

SPECIMEN

Endometrium.

GROSS

Received multiple greyish white tissue pieces.

Microscopy

- I. Section examined shows small endometrial glands with areas of cystically dilated glands.
- II. No granuloma and no malignant cell seen.

Reference

- i) Rosai and Ackerman's Surgical Pathology.
- ii) Modern Surgical Pathology.

Gulshan Yadav, MD
Consultant Pathologist